

Imagens em Oncologia

Autores:

  Susana Sarandão¹, Mavilde Arantes², Fausto Sousa¹

Afiliação:

- ¹ Department of External Radiotherapy. Instituto Português de Oncologia do Porto FG, EPE. Porto. Portugal.
- ² Division of Neuroradiology, Department of Radiology. Instituto Português de Oncologia do Porto FG, EPE. Porto. Portugal.

ORCID:

Susana Sarandão – 0000-0003-0282-4663

Autor para correspondência:

Susana Maria Sarandão de Sousa
Rua Dr. António Bernardino Almeida
4200-072 Porto, Portugal
susana.sarandao.sousa@ipopoporto.min-saude.pt

Recebido/Received: 2021-09-05

Aceite/Accepted: 2022-10-14

Published/Publicado: 2022-11-11

© Author(s) (or their employer(s)) and Port J Oncol 2022. Re-use permitted under CC BY-NC. No commercial re-use.
© Autor (es) (ou seu (s) empregador (es)) e Rev Port Oncol 2022. Reutilização permitida de acordo com CC BY-NC. Nenhuma reutilização comercial.

Diffuse osteolytic metastases of prostate adenocarcinoma

Metastização osteolítica difusa de adenocarcinoma da próstata

Keywords: Metastases; Osteolytic; Prostate Cancer; Computed tomography; Magnetic Resonance Imaging.

Palavras-chave: Metástases; Osteolítico; Cancro da Próstata; Tomografia Computorizada; Ressonância Magnética.

A 52-year-old man presented with a 2-month history of low back pain. Computed tomography (CT) of thoracolumbar spine showed diffuse osteolytic bone metastases (**Fig. 1**). Physical examination revealed a digital rectal exam compatible with frozen pelvis. His prostate-specific antigen

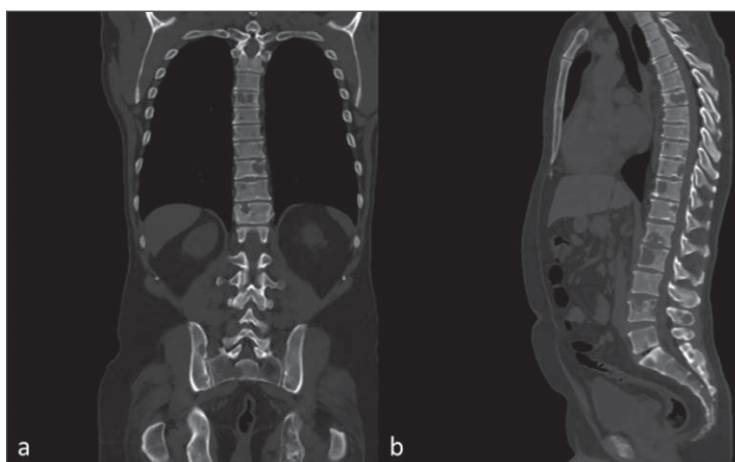

Figure 1. CT showing multiple osteolytic bone metastases in a patient with prostate adenocarcinoma. (a) Coronal and (b) sagittal planes. (white arrows)



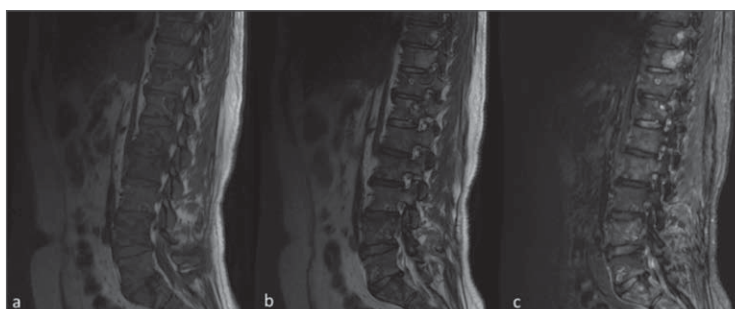

Figure 2. Sagittal T1-weighted (a), T2-weighted (b) and STIR (c) MRI displaying osteolytic bone metastases of a prostate adenocarcinoma.

(PSA) was 4935 ng/ml. A prostate biopsy was done and the subsequent histology confirmed an adenocarcinoma Gleason 8 (4+4). He underwent spine magnetic resonance imaging (MRI) which confirmed diffuse osteolytic bone metastases (**Fig. 2**). The patient was initiated on hormone therapy and systemic chemotherapy, as well as palliative radiation therapy for bone pain relief.

Prostate cancer commonly metastasizes to bone, and the metastases are typically radiologically osteoblastic.¹ Presentation with diffuse osteolytic bone metastases is rare and only a few case reports exist in the medical literature.²⁻⁴ Prostate cancer should be contemplated in the differential diagnosis when evaluating male patients with osteolytic bone lesions.

Contributorship Statement / Declaração de Contribuição

SS: collection, analysis and interpretation of data, writing the manuscript, critical review and final approval.

FS and MA: critical review and final approval.

Responsabilidades Éticas

Conflitos de Interesse: Os autores declaram a inexistência de conflitos de interesse na realização do presente trabalho.

Fontes de Financiamento: Não existiram fontes externas de financiamento para a realização deste artigo.

Confidencialidade dos Dados: Os autores declaram ter seguido os protocolos da sua instituição acerca da publicação dos dados de doentes.

Consentimento: Consentimento do doente para publicação

obtido.

Proveniência e Revisão por Pares: Não comissionado; revisão externa por pares.

Ethical Disclosures

Conflicts of Interest: The authors have no conflicts of interest to declare.

Financing Support: This work has not received any contribution, grant or scholarship.

Confidentiality of Data: The authors declare that they have followed the protocols of their work center on the publication of data from patients.

Patient Consent: Consent for publication was obtained.

Provenance and Peer Review: Not commissioned; externally peer reviewed.

References / Referências

1. Litwin MS, Tan HJ. The diagnosis and treatment of prostate cancer: a review. JAMA. 2017; 317(24):2532-42.
2. Segamwenge IL, Mgori NK, Abdallahyussuf S, et al. Cancer of the prostate presenting with diffuse osteolytic metastatic bone lesions: a case report. J Med Case Rep. 2012; 6:425.
3. Rajendiran G, Green L, Chhabra G. A rare presentation of prostate cancer with diffuse osteolytic metastases and PSA of 7242 ng/ml. Int J Case Rep Image. 2011; 2(9):16-20.
4. Migita T, Maeda K, Ogata N. A case of prostate cancer associated with osteolytic bone metastases. Hinyokika Kyo. 1999; 45(5):371-374.